Cervical anatomy

Christine Black
Consultant Sexual and Reproductive Health
Sandyford

Nulliparous cervix



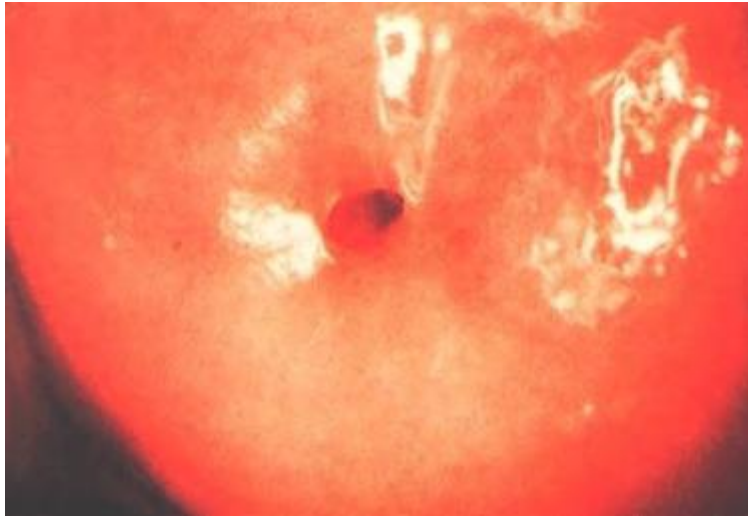

Parous cervix



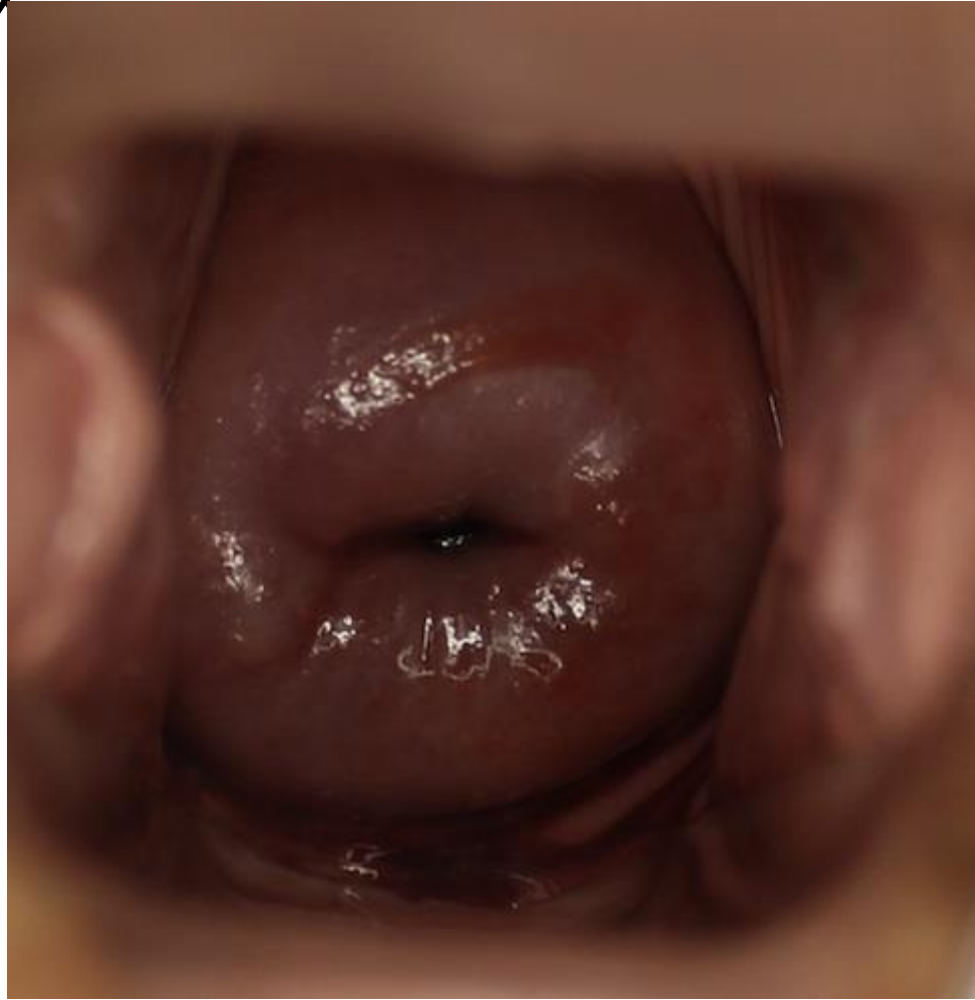

Fetal



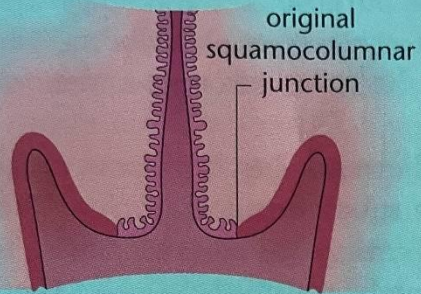

Pre-pubertal



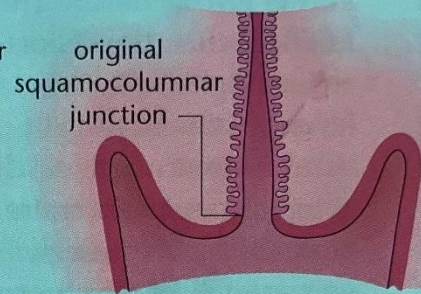

Post-adolescent eversion



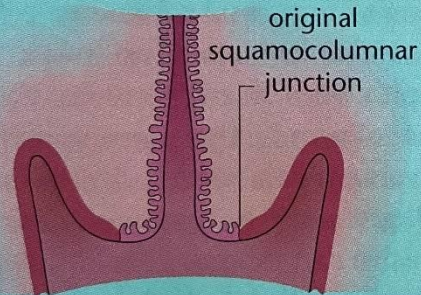

Post-adolescent transformation zone



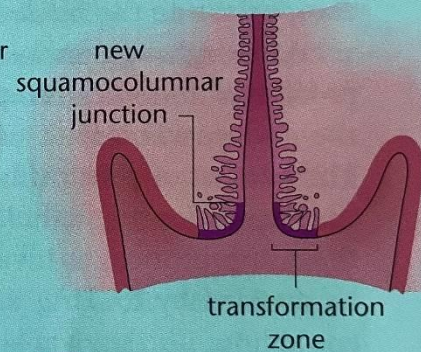

Post-menopausal



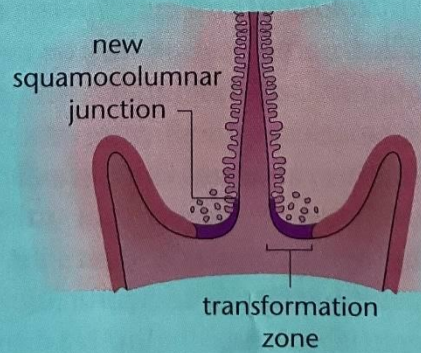

Ectopy



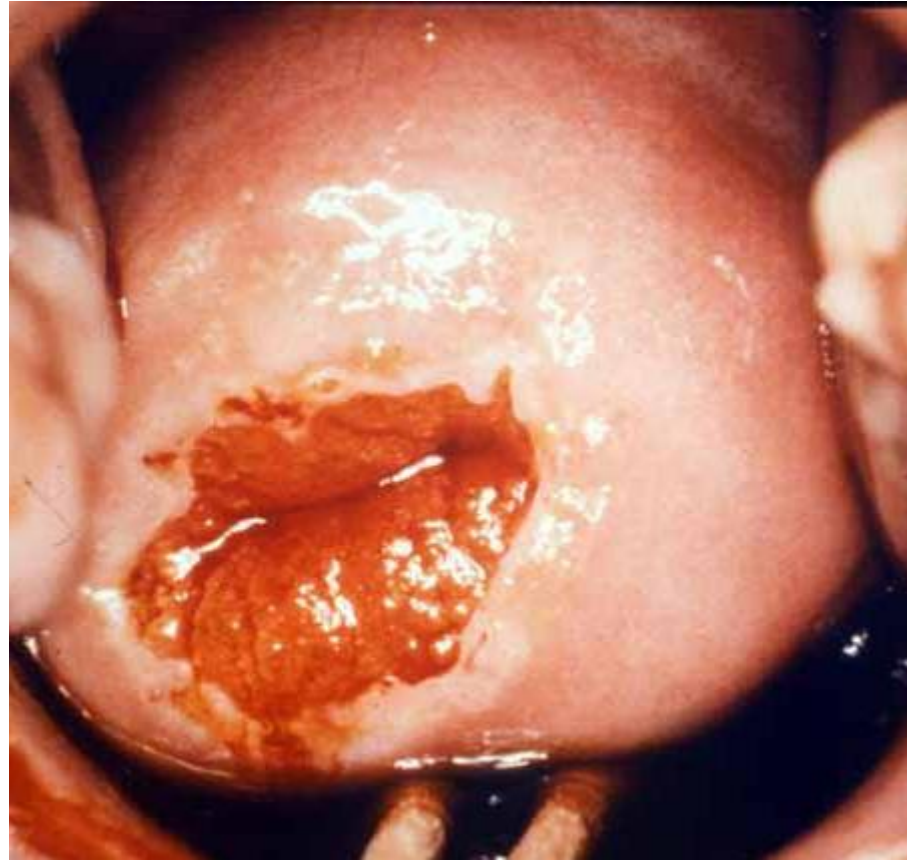

Fetal



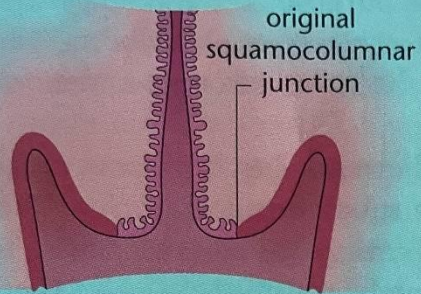

Pre-pubertal



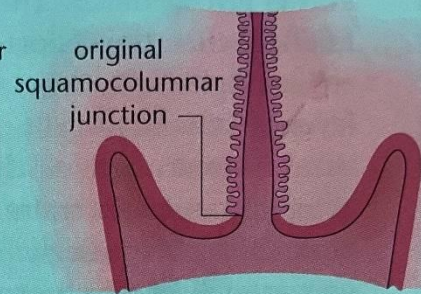

Post-adolescent eversion



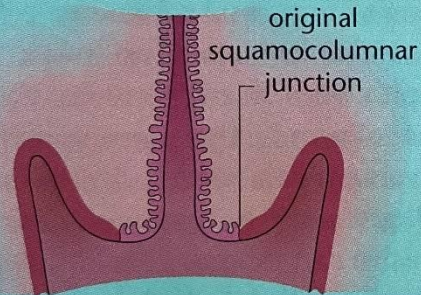

Post-adolescent transformation zone



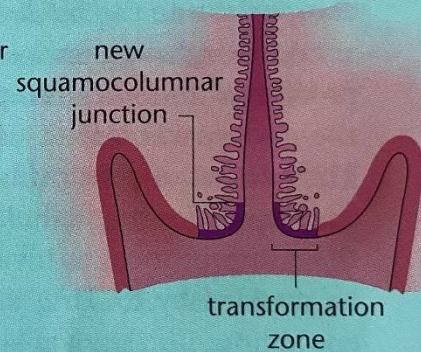

Post-menopausal



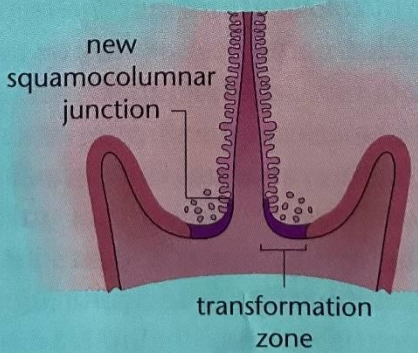

Narbothian follicles



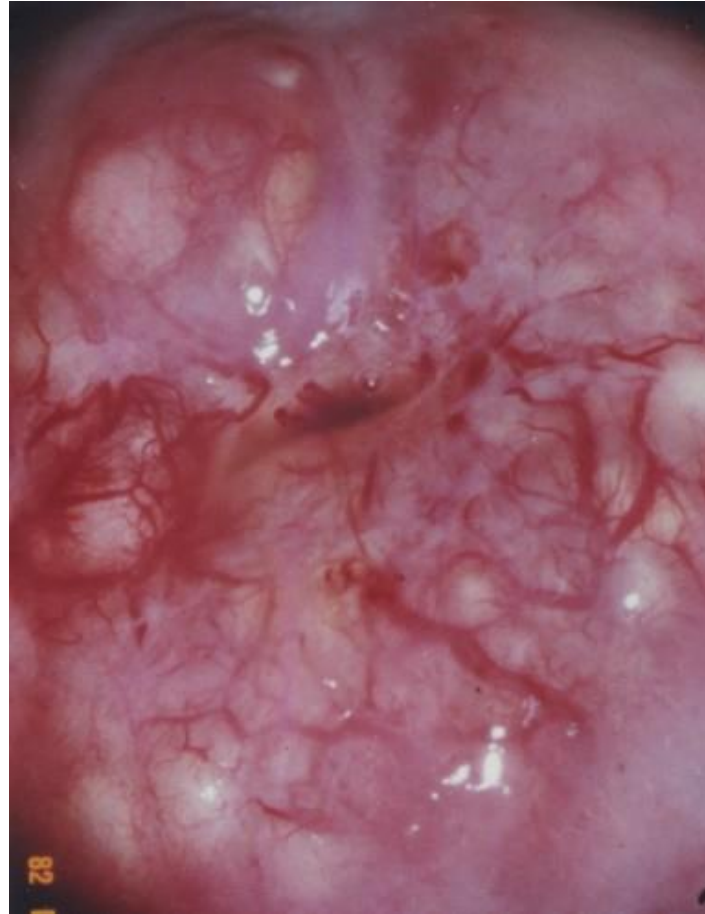

Narbothian follicles



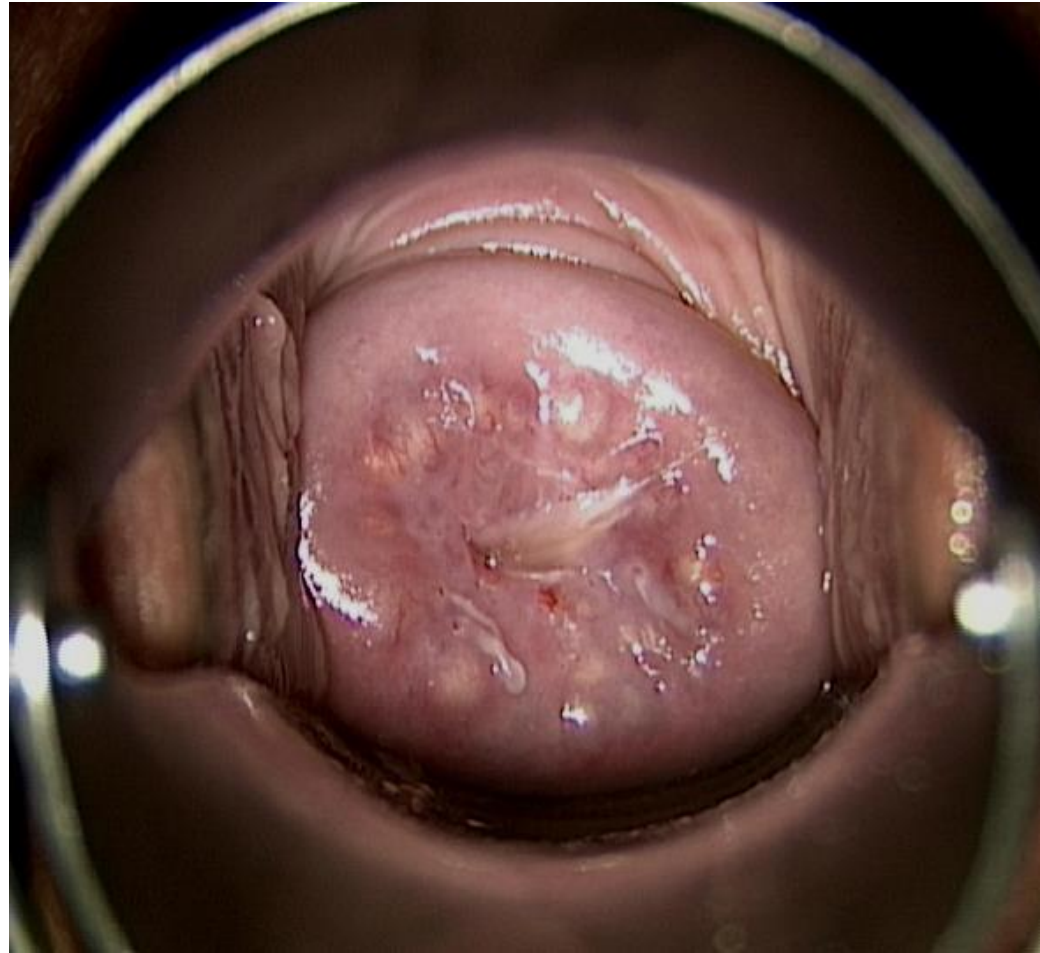

Fetal



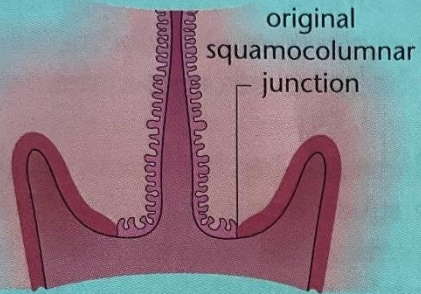

Pre-pubertal



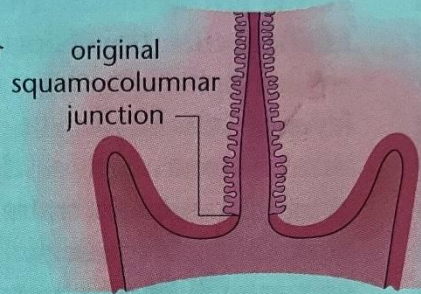

Post-adolescent eversion



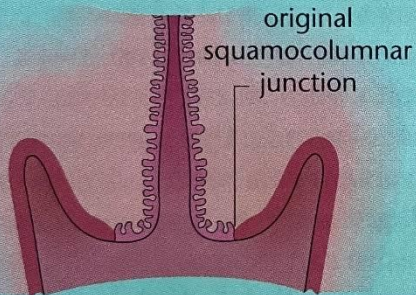

Post-adolescent transformation zone



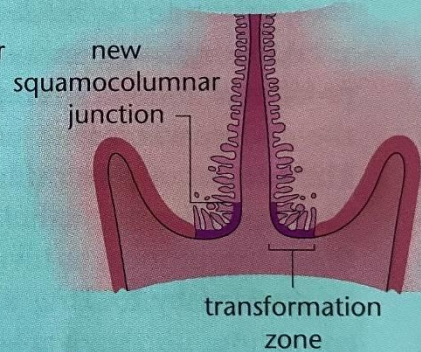

Post-menopausal



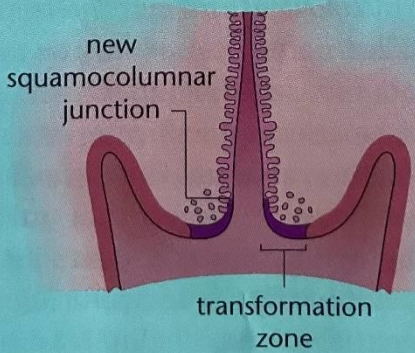

Postmenopausal



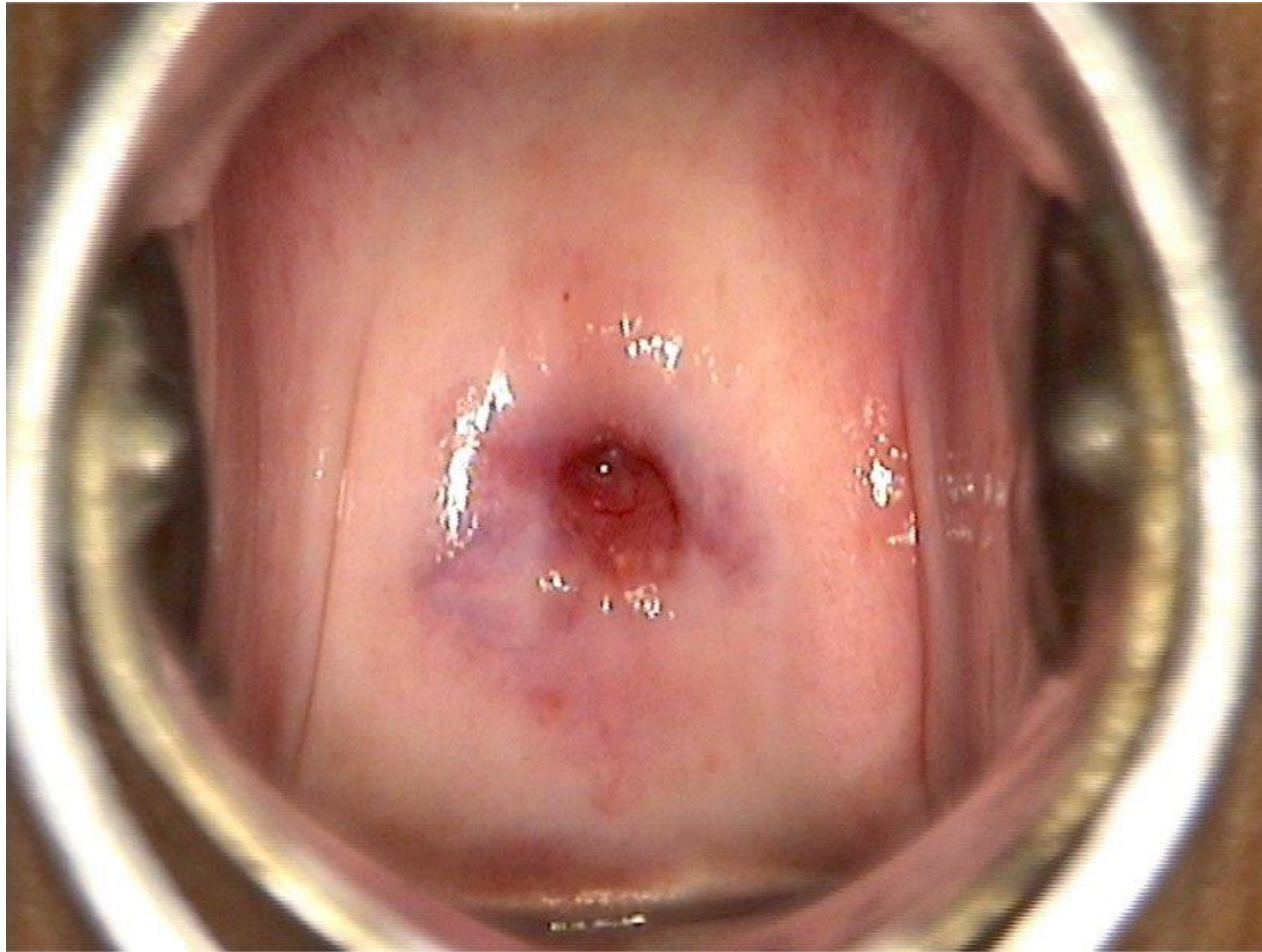

Cervical screening professional videos on Vimeo

Cervical polyp



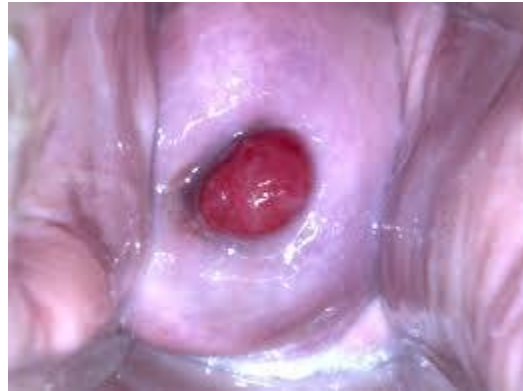

Fibroid polyp



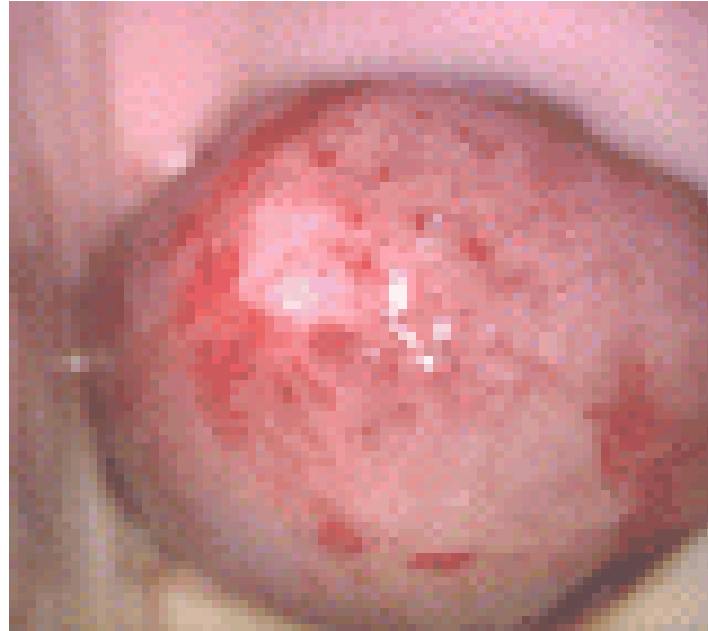

Endometriosis



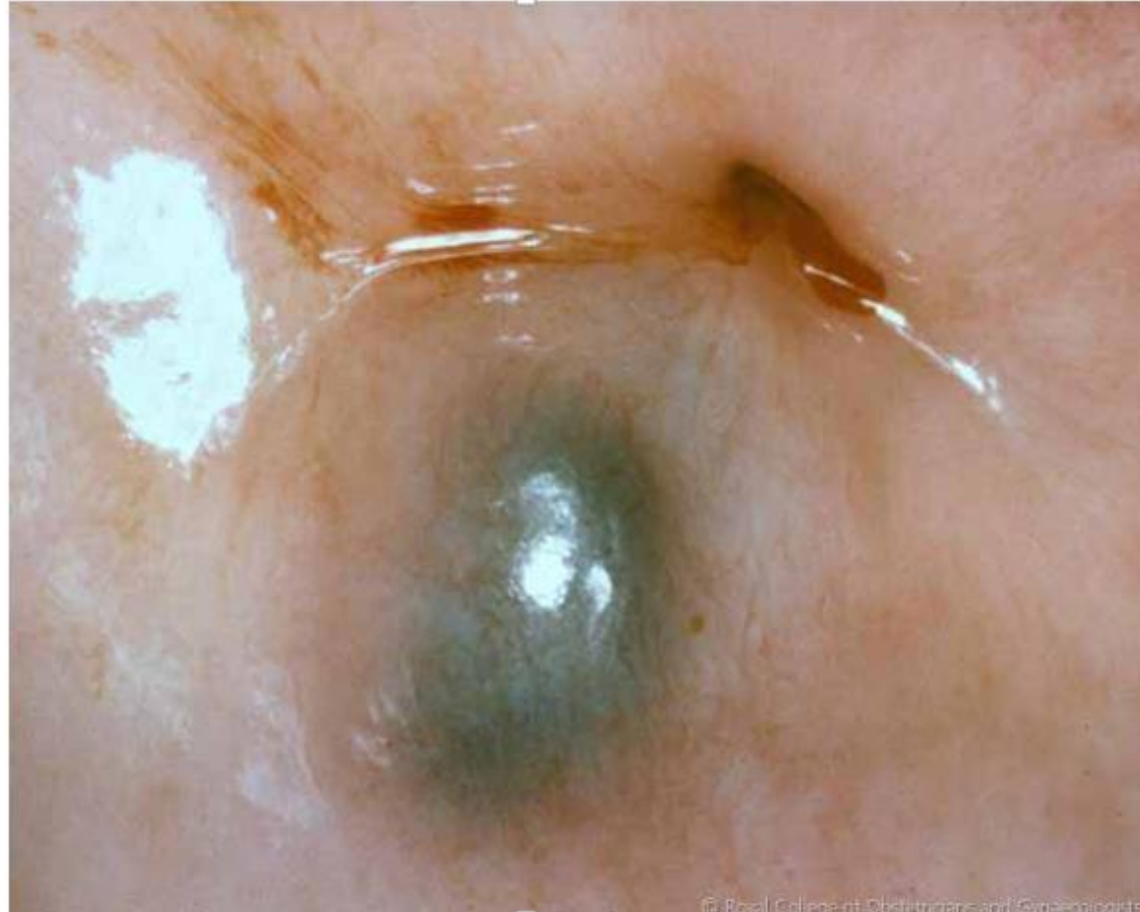

Post treatment cervix



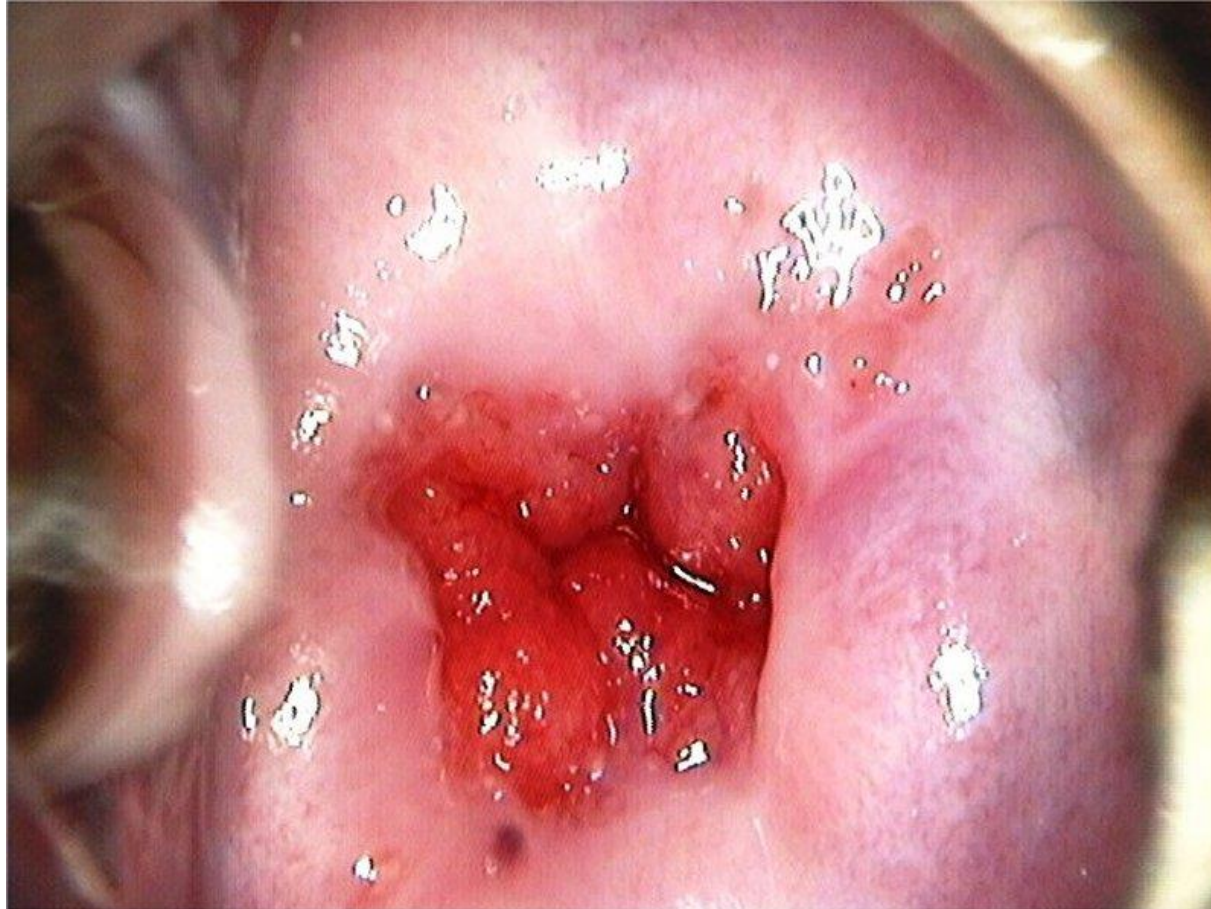

Cervical wart



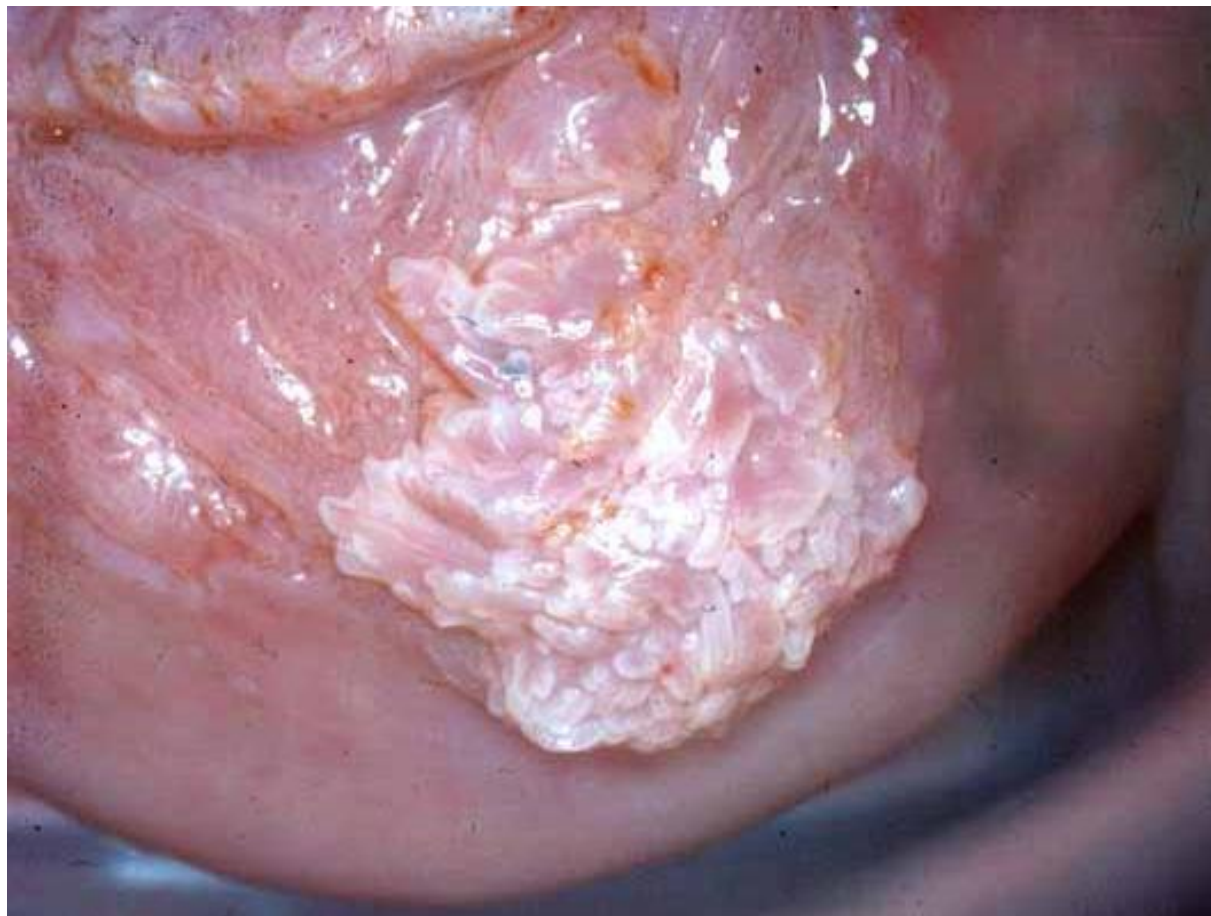

Cervical cancer



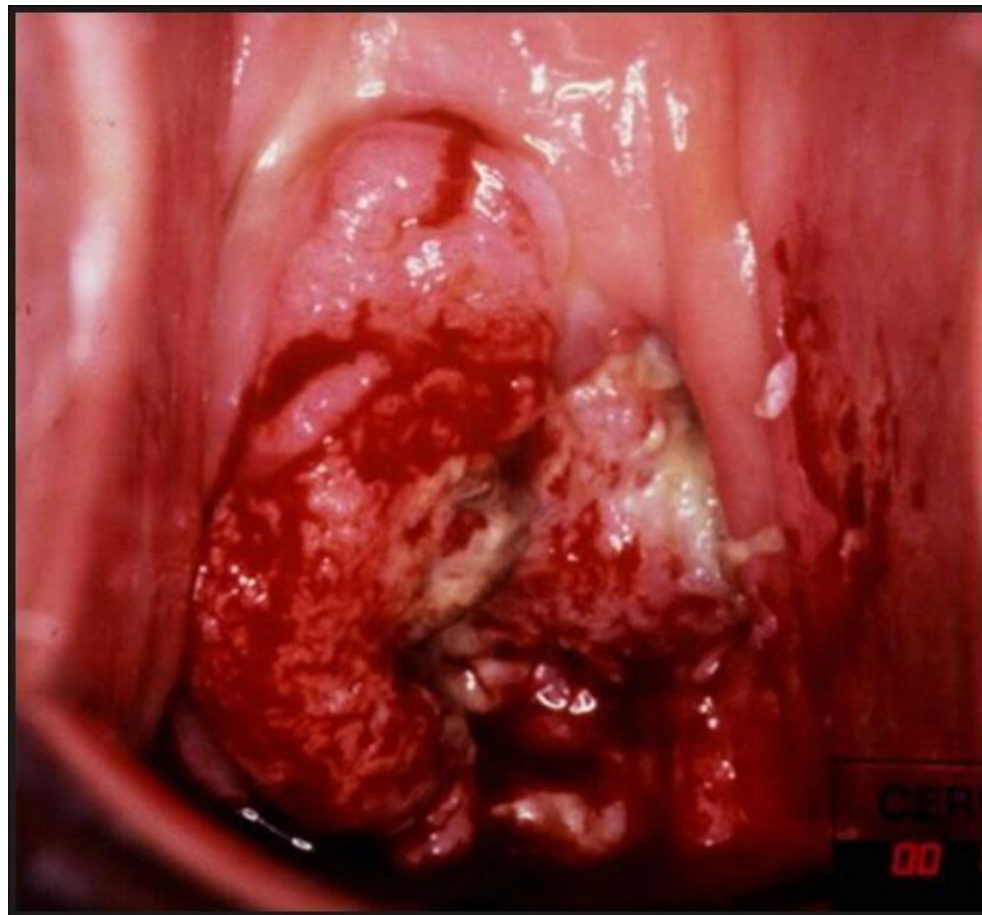

Resources

- [Cervix Photo Galleries | Beautiful Cervix Project](#)
- [BSCCP | Image Gallery](#)
- [Image library | DermNet \(dermnetnz.org\)](#)

- [Colposcopy Digital Atlas \(iarc.fr\)](#)